

ID : 17-1560

Ethnicity : Asian

Technician :

Name: B.LINGAPPA

Gender : Male

Fixation : OS(L) Macula

DOB : 5/9/1944

Age : 72 Scan : 3D(6.0 x 6.0mm - 512 x 128)

OS(L)

Image Quality : 34 mode : Fine(2.0.0)  
Capture Date : 2/5/2017

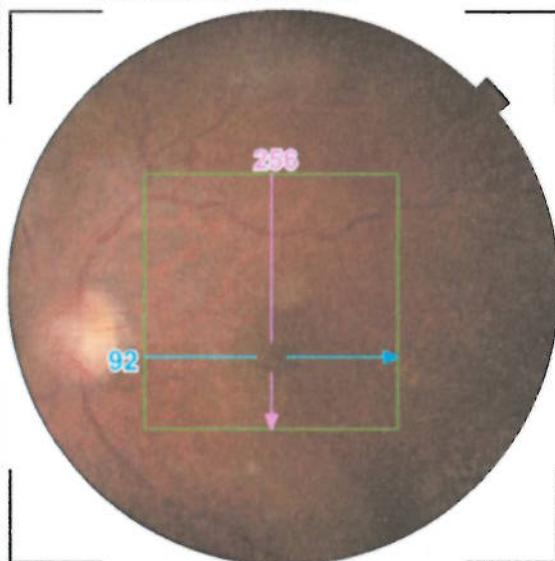

Retinal thickness map ILM - RPE / Red-free



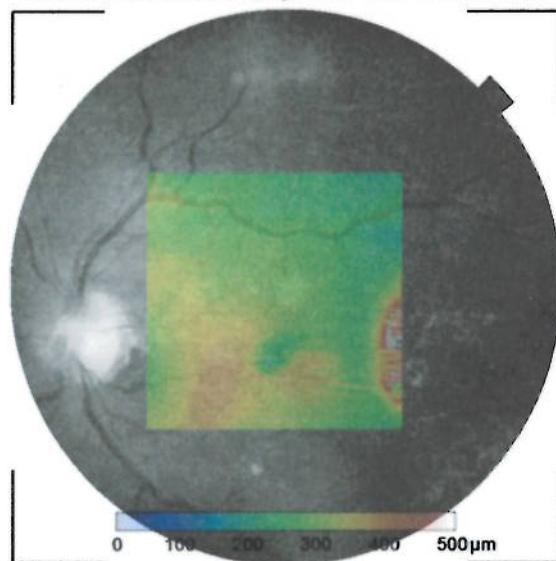

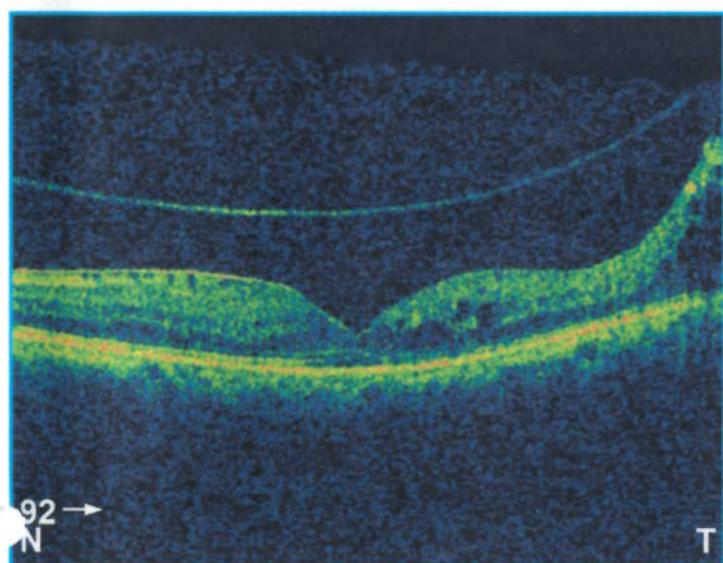

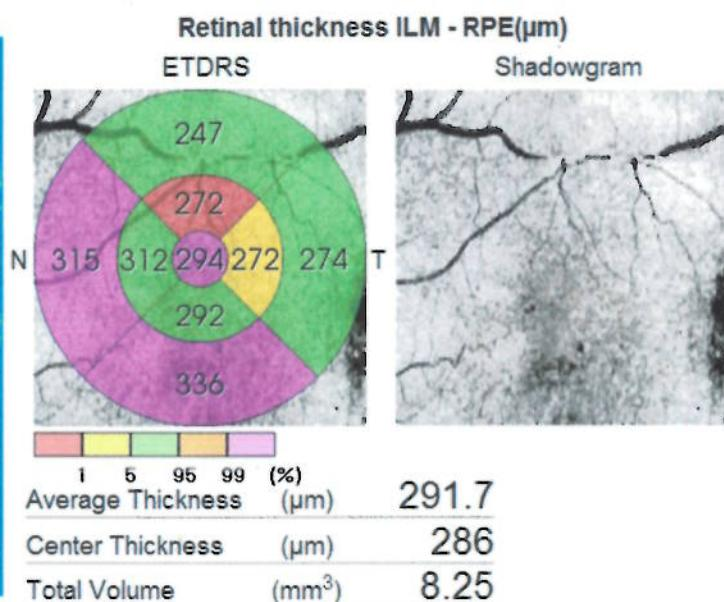

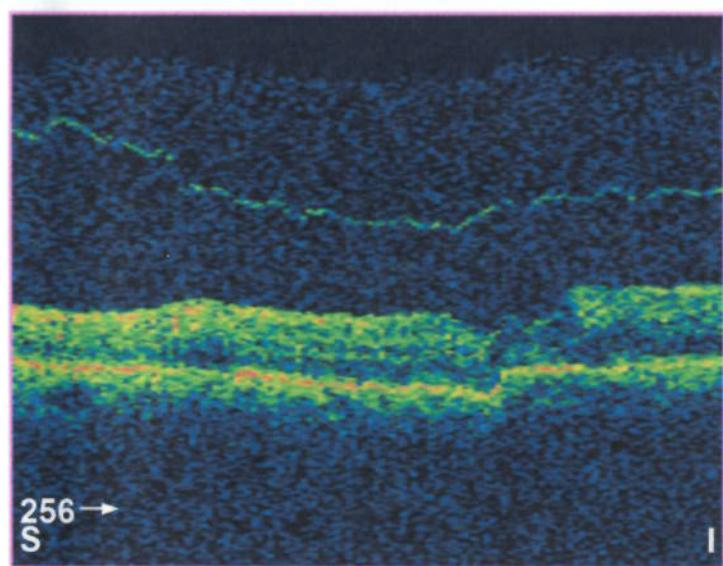

ILM - RPE Map

RPE Surface



Comments :

pVD +  
ERM +  
Intraretinal cystic spaces , RPE - ok

Signature :

Date :